Bone

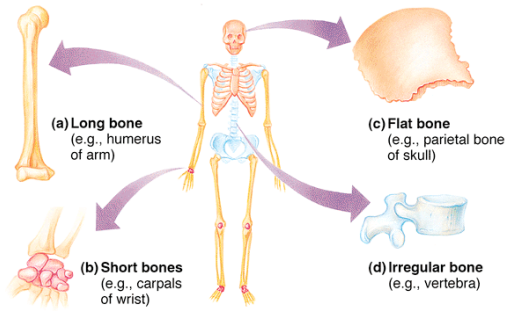

© BENJAMIN/CUMMINGS



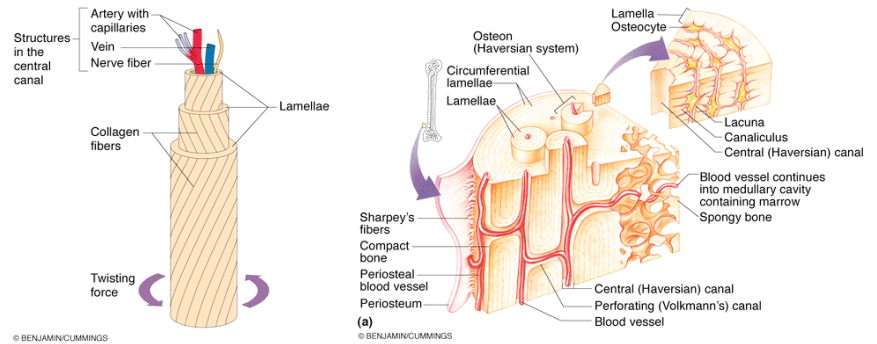

© BENJAMIN/CUMMINGS

© BENJAMIN/CUMMINGS

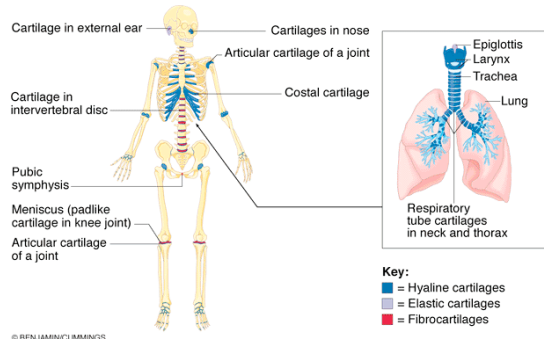

Key:
 ■ = Hyaline cartilages
 ■ = Elastic cartilages
 ■ = Fibrocartilages

© BENJAMIN/CUMMINGS



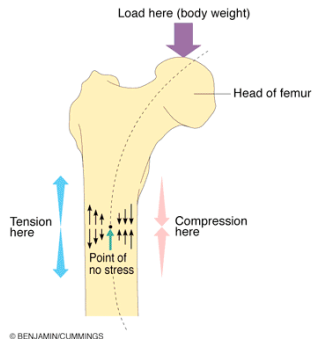

© BENJAMIN/CUMMINGS



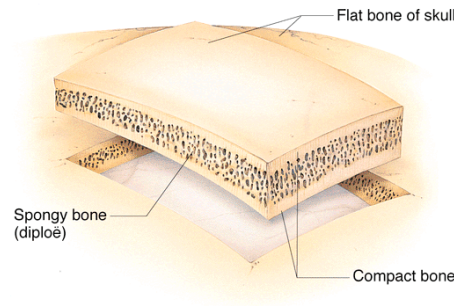

© BENJAMIN/CUMMINGS



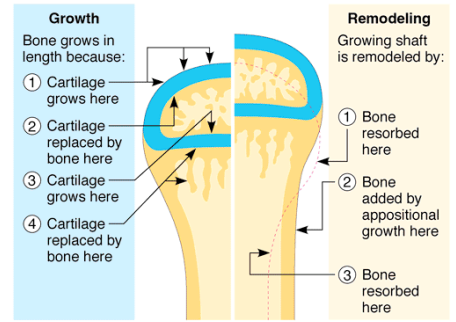

© BENJAMIN/CUMMINGS



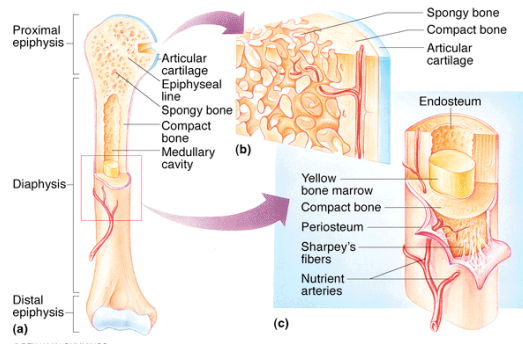

© BENJAMIN/CUMMINGS



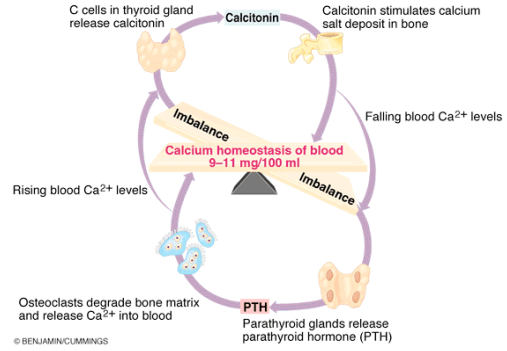

© BENJAMIN/CUMMINGS



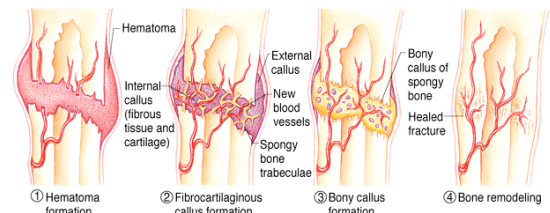

© BENJAMIN/CUMMINGS